

Patient Name	Mrs. CHANDERWATI	Client Name	Arban Hospital	Specimen Received	21/09/17
Age/Sex	50/F	Client Code	MolQ1684P	Specimen Type	Tissue
Patient ID	011709220124	Ref. Doctor		Collection Date	21/09/17
Specimen ID	MOLQ/B-738/17			Report Date	25/09/17

SURGICAL PATHOLOGY REPORT

Cholecystitis with cholelithiasis , Gall Bladder.

DIAGNOSIS

CHOLECYSTITIS WITH CHOLELITHIASIS.

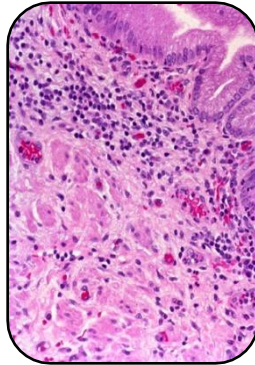

SPECIMEN

Gall Bladder.

GROSS

- 1) Received 7.5x2cm long gall bladder .
- 2) All ready cut open no stone present.

Microscopy

- 1) Section examined shows ulcerative mucosa and rokitansky aschoff sinus with lymphocyte within fibrocollagenous tissue.

Note : All biopsy specimen will be stored for 15 (fifteen)days, block and slides for 5(five) years only from the time of receipt at the laboratory. No request ,for any of the above ,will be entertained after the due date.

Reference

- i) Rosai and Ackerman's Surgical Pathology.
- ii) Modern Surgical Pathology.

Gulshan Yadav, MD
Consultant Pathologist