

<b>Patient Name</b> MR. MANOJ KUMAR	<b>Client Name</b> Apex Citi Hospital	<b>Specimen Received</b> 21/09/17
<b>Age/Sex</b> 46/M		<b>Specimen Type</b> Tissue
<b>Patient ID</b> 011709210084	<b>Client Code</b> MolQ1580P	<b>Collection Date</b> 21/09/17
<b>Specimen ID</b> MOLQ/B-733/17	<b>Ref.</b>	<b>Report Date</b> 25/09/17

## SURGICAL PATHOLOGY REPORT

### Acute Appendicitis , Appendix

#### DIAGNOSIS

**ACUTE APPENDICITIS**

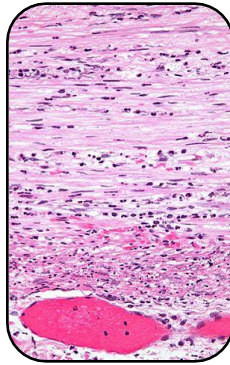

#### SPECIMEN

Appendix

#### GROSS

1) Received 3x1.2cm long appendix received.

#### Microscopy

- 1) Section examined shows lymphoid follicles with ulcerative mucosa .
- 2) Deeper tissue shows inflammatory infiltrate .

**Note :** All biopsy specimen will be stored for 15 (fifteen)days, block and slides for 5(five) years only from the time of receipt at the laboratory. No request ,for any of the above ,will be entertained after the due date.

#### Reference

- i) Rosai and Ackerman's Surgical Pathology.
- ii) Modern Surgical Pathology.

**Gulshan Yadav, MD**  
**Consultant Pathologist**

Report generated at MolQ Laboratory, Gurgaon