

Product of conception.

<b>Patient Name</b>	MRS SHANNO DEVI	<b>Client Name</b>	Bio-Science X Ray Lab	<b>Specimen Received</b>	15/09/17
<b>Age/Sex</b>	30/F	<b>Client Code</b>	MOLQ11139P	<b>Specimen Type</b>	Tissue
<b>Patient ID</b>	011709150181	<b>Ref. Doctor</b>		<b>Collection Date</b>	15/09/17
<b>Specimen ID</b>	MOLQ/B-714/17			<b>Report Date</b>	22/09/17

## SURGICAL PATHOLOGY REPORT

### Product of conception , Endometrium biopsy

#### DIAGNOSIS

**PRODUCT OF CONCEPTION.**

**ADVICE: KINDLY CORRELATE CLINICALLY AND RADIOLOGICALLY.**



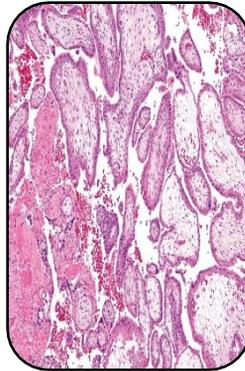

#### SPECIMEN

Endometrium biopsy

#### GROSS

1) Received multiple greyish white tissue pieces.

#### Microscopy

1) Section examined shows large number of blood clot, inflammatory cell (polymorphs and lymphocytes), muscle bundle, degenerated trophoblastic cells and calcified tissue.

**Note :** All biopsy specimen will be stored for 15 (fifteen)days, block and slides for 5(five) years only from the time of receipt at the laboratory. No request ,for any of the above ,will be entertained after the due date.

#### Reference

- i) Rosai and Ackerman's Surgical Pathology.
- ii) Modern Surgical Pathology.

A handwritten signature in black ink, appearing to read 'Gulshan'.

**Gulshan Yadav, MD**  
**Consultant Pathologist**

*Report generated at MolQ Laboratory, Gurgaon*