

Patient Name	MRS. ANEESHA	Client Name	Multispeciality Hospital- Gurgaon	Specimen Received	15/09/2017
Age/Sex	30/F	Client Code	MOLQ1269P	Specimen Type	Tissue
Patient ID	011709150020	Ref. Doctor		Collection Date	15/09/2017
Specimen ID	MOLQ/B-713/17			Report Date	20/09/2017

SURGICAL PATHOLOGY REPORT

Haemangioma with non specific inflammation , Haemangioma

DIAGNOSIS

HAEMANGIOMA WITH NON SPECIFIC INFLAMMATION

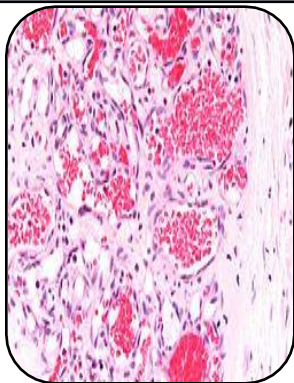

SPECIMEN

Haemangioma

GROSS

1) Received 1x1cm greyish white tissue piece.

Microscopy

1) Section examined shows Squamous lining epithelium and deeper tissue shows fibrocollagenous tissue , glands , blood vessels and mononuclear inflammatory cells.

Note : All biopsy specimen will be stored for 15 (fifteen)days, block and slides for 5(five) years only from the time of receipt at the laboratory. No request ,for any of the above ,will be entertained after the due date.

Reference

- i) Rosai and Ackerman's Surgical Pathology.
- ii) Modern Surgical Pathology.

Gulshan Yadav, MD
Consultant Pathologist

Report generated at MolQ Laboratory, Gurgaon