

Patient Name	MR VIRENDER PRASAD	Client Name	Apex Citi Hospital	Specimen Received	13/09/17
Age/Sex	47/M	Client Code	MolQ1580P	Specimen Type	Tissue
Patient ID	011709130162	Ref. Doctor		Collection Date	13/09/17
Specimen ID	MOLQ/B-702/17			Report Date	18/09/17

SURGICAL PATHOLOGY REPORT

Non specific inflammatory, Fistula

DIAGNOSIS

NON SPECIFIC INFLAMMATORY

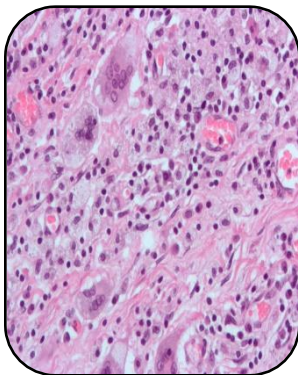

SPECIMEN

Fistula

GROSS

- Received 4x3cm greyish white tissue piece with tracked.

Microscopy

- Section examined shows Squamous lining epithelial having round nuclear dipper shows fibrocollagenous tissue gland , blood vessels and inflammatory cell.

Note : All biopsy specimen will be stored for 15 (fifteen)days, block and slides for 5(five) years only from the time of receipt at the laboratory. No request ,for any of the above ,will be entertained after the due date.

Reference

- Rosai and Ackerman's Surgical Pathology.
- Modern Surgical Pathology.

Gulshan Yadav, MD
Consultant Pathologist