

Patient Name Mr. JUBER
Age/Sex 16/M
Patient ID 011709120054
Specimen ID MOLQ/B-698/17

Client Name Civil Hospital-P
Client Code MolQ1681P
Ref. Doctor

Specimen Received 12/09/17
Specimen Type Tissue
Collection Date 12/09/17
Report Date 16/09/17

SURGICAL PATHOLOGY REPORT

Acute Appendicitis , Appendix.

DIAGNOSIS

ACUTE APPENDICITIS.

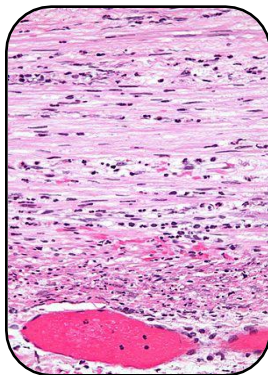

SPECIMEN

Appendix.

GROSS

- 1) Received 7x1.1cm long appendix.
- 2) Cut section shows fecolith.

Microscopy

- 1) Section examined shows lymphoid follicles with ulcerative mucosa.
- 2) Deeper tissue shows inflammatory infiltrate.

Note : All biopsy specimen will be stored for 15 (fifteen) days, block and slides for 5 (five) years only from the time of receipt at the laboratory. No request, for any of the above, will be entertained after the due date.

Reference

- i) Rosai and Ackerman's Surgical Pathology.
- ii) Modern Surgical Pathology.

A handwritten signature in black ink, appearing to read 'Gulshan'.

Gulshan Yadav, MD
Consultant Pathologist