

Patient Name MR. FIROZ
Age/Sex 25/M
Patient ID 011709110259
Specimen ID MOLQ/B-696/17

Client Name S.R. Diagnostics
Client Code MolQ1528CM
Ref. Doctor

Specimen Received 11/09/17
Specimen Type Tissue
Collection Date 11/09/17
Report Date 16/09/17

SURGICAL PATHOLOGY REPORT

Atrophic testes , Undescended testes

DIAGNOSIS

ATROPHIC TESTES.

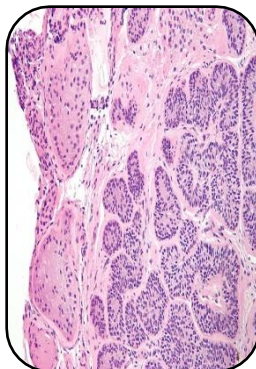

SPECIMEN

Undescended testes

GROSS

1) Received 5x2.8cm greyish white tissue piece.

Microscopy

- 1) Section examined shows seminiferous tubules with thick basement membrane.
- 2) No granuloma and no malignant cell seen.

Note : All biopsy specimen will be stored for 15 (fifteen)days, block and slides for 5(five) years only from the time of receipt at the laboratory. No request ,for any of the above ,will be entertained after the due date.

Reference

- i) Rosai and Ackerman's Surgical Pathology.
- ii) Modern Surgical Pathology.

A handwritten signature in black ink, appearing to read 'Gulshan', written over a light blue rectangular background.

Gulshan Yadav, MD
Consultant Pathologist

Report generated at MolQ Laboratory, Gurgaon