

Patient Name	MRS. SUSHMA	Client Name	Apex Citi Hospital	Specimen Received	05/09/17
Age/Sex	33/F	Client Code		Specimen Type	Tissue
Patient ID	011709050088	Ref. Doctor		Collection Date	05/09/17
Specimen ID	MOLQ/B-682/17			Report Date	16/09/17

SURGICAL PATHOLOGY REPORT

Leiomyoma , Fibroid Uterine

DIAGNOSIS

LEIOMYOMA.

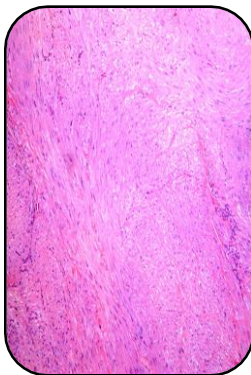

SPECIMEN

Fibroid Uterine

GROSS

- 1) Received 1x2cm greyish white tissue piece.

Microscopy

- 1) Section examined shows interlacing muscle bundles.
- 2) No granuloma and no malignant cells seen.

Note : All biopsy specimen will be stored for 15 (fifteen)days, block and slides for 5(five) years only from the time of receipt at the laboratory. No request ,for any of the above ,will be entertained after the due date.

Reference

- i) Rosai and Ackerman's Surgical Pathology.
- ii) Modern Surgical Pathology.



Gulshan Yadav, MD
Consultant Pathologist