

Patient Name	MRS. BHATERI DEVI	Client Name	Arban Hospital	Specimen Received	05/09/17
Age/Sex	40/F	Client Code	MolQ1684P	Specimen Type	Tissue
Patient ID	011709050254	Ref. Doctor		Collection Date	05/09/17
Specimen ID	MOLQ/B-683/17			Report Date	13/09/17

SURGICAL PATHOLOGY REPORT

Uterus

DIAGNOSIS

KINDLY CORRELATE CLINICALLY AND RADIOLOGICALLY.

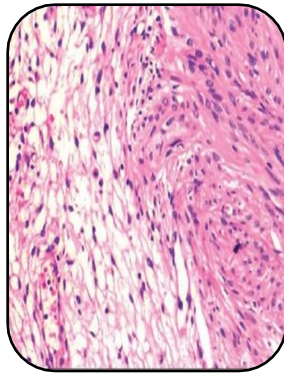

SPECIMEN:

Uterine fibroid

GROSS :

1) Received 1x1.5cm greyish white tissue piece

Microscopy

- 1) Section examined shows muscle bundles having oval nucleus.
- 2) No endometrial cell seen.
- 3) No granuloma and no malignant cell seen.

Note : All biopsy specimen will be stored for 15 (fifteen) days, block and slides for 5 (five) years only from the time of receipt at the laboratory. No request, for any of the above, will be entertained after the due date.

Reference

- i) Rosai and Ackerman's Surgical Pathology.
- ii) Modern Surgical Pathology.

Gulshan Yadav, MD
Consultant Pathologist