

Patient Name	MRS. MAMTA	Client Name	Accurate Path (Agra)	Specimen Received	02/09/17
Age/Sex	26/F	Client Code		Specimen Type	Tissue
Patient ID	011709020236	Ref. Doctor		Collection Date	02/09/17
Specimen ID	MOLQ/B-673/17			Report Date	10/09/17

SURGICAL PATHOLOGY REPORT

Tonsillitis , Tonsil Biopsy

DIAGNOSIS

TONSILLITIS.

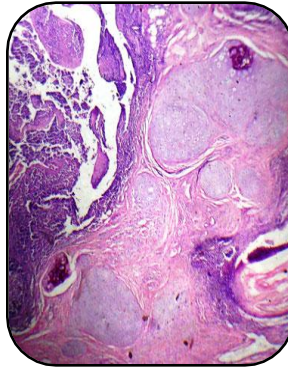

SPECIMEN

Tonsil Biopsy

GROSS

- 1) Received two tissue pieces 3x2cm and 2x2.5cm greyish white tissue pieces.

Microscopy

- 1) Section examined shows lining epithelium having small round nucleus.
- 2) Deeper tissue shows blood vessels, fibrocollagenous tissue.
- 3) No granuloma seen.

Note : All biopsy specimen will be stored for 15 (fifteen)days, block and slides for 5(five) years only from the time of receipt at the laboratory. No request ,for any of the above ,will be entertained after the due date.

Reference

- i) Rosai and Ackerman's Surgical Pathology.
- ii) Modern Surgical Pathology.

Gulshan Yadav, MD
Consultant Pathologist

Report generated at MolQ Laboratory, Gurgaon