

<b>Patient Name</b>	Mrs. RAJWATIC	<b>Client Name</b>	Goyal Ultrasound & Diagnostic Center	<b>Specimen Received</b>	29/08/17
<b>Age/Sex</b>	65/F	<b>Client Code</b>	MolQ1664P	<b>Specimen Type</b>	Tissue
<b>Patient ID</b>	011708250217	<b>Ref. Doctor</b>		<b>Collection Date</b>	29/08/17
<b>Specimen ID</b>	MOLQ/B-653/17			<b>Report Date</b>	02/09/17

## SURGICAL PATHOLOGY REPORT

### Atrophic Endometrium , uterus without cervix

#### DIAGNOSIS

**ATROPHIC ENDOMETRIUM.**

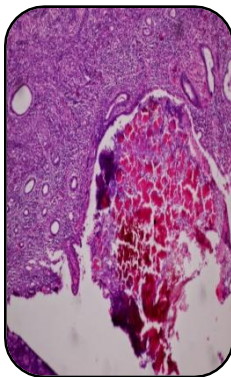

#### SPECIMEN

uterus without cervix

#### GROSS

- 1) Received 5x3cm long uterus without cervix.

#### Microscopy

- 1) Section examined shows no endometrial glands.
- 2) Myometrium shows muscle bundles.

**Note :** All biopsy specimen will be stored for 15 (fifteen)days, block and slides for 5(five) years only from the time of receipt at the laboratory. No request ,for any of the above ,will be entertained after the due date.

#### Reference

- i) Rosai and Ackerman's Surgical Pathology.
- ii) Modern Surgical Pathology.

A handwritten signature in black ink, appearing to read 'Gulshan'.

**Gulshan Yadav, MD**  
Consultant Pathologist