

Patient Name	Mrs. SHAKUNTALA	Client Name	Goyal Ultrasound & Diagnostic Center	Specimen Received	29/08/17
Age/Sex	50/F	Client Code	MolQ1664P	Specimen Type	Tissue
Patient ID	011708290143	Ref. Doctor		Collection Date	29/08/17
Specimen ID	MOLQ/B-663/17			Report Date	01/09/17

SURGICAL PATHOLOGY REPORT

Cholecystitis with Cholelithiasis , Gall Bladder

DIAGNOSIS

CHOLECYSTITIS WITH CHOLELITHIASIS.

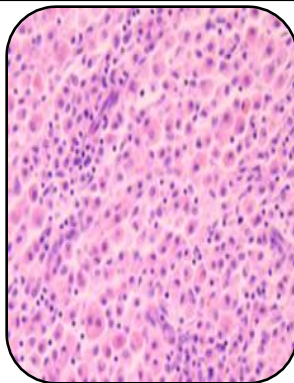

SPECIMEN

Gall Bladder

GROSS

1) Received 6x4cm long gall bladder with tiny stones.

Microscopy

1) Section examined shows ulcerative mucosa and rokitansky aschoff sinus with lymphocytes within fibrocollagenous tissue.

Note : All biopsy specimen will be stored for 15 (fifteen)days, block and slides for 5(five) years only from the time of receipt at the laboratory. No request ,for any of the above ,will be entertained after the due date.

Reference

- i) Rosai and Ackerman's Surgical Pathology.
- ii) Modern Surgical Pathology.

Gulshan Yadav, MD
Consultant Pathologist