

Patient Name	MRS. POONAM	Client Name	Lifeaid Wellness Centre	Specimen Received	29/08/17
Age/Sex	26/F	Client Code	MOLQ1123CM	Specimen Type	Tissue
Patient ID	011708290127	Ref. Doctor		Collection Date	29/08/17
Specimen ID	MOLQ/B-662/17			Report Date	01/09/17

SURGICAL PATHOLOGY REPORT

Right fallopian tube confirmed and unremarkable, Right fallopian tube

DIAGNOSIS

RIGHT FALLOPIAN TUBE CONFIRMED AND UNREMARKABLE



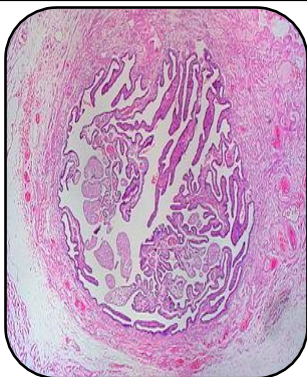

SPECIMEN

Right fallopian tube

GROSS

1) Received 2x0.4cm greyish white tubular tissue piece.

Microscopy

1) Section examined shows tubal lining epithelium with fibrocollagenous tissue.

Note : All biopsy specimen will be stored for 15 (fifteen)days, block and slides for 5(five) years only from the time of receipt at the laboratory. No request ,for any of the above ,will be entertained after the due date.

Reference

- i) Rosai and Ackerman's Surgical Pathology.
- ii) Modern Surgical Pathology.

Gulshan Yadav, MD
Consultant Pathologist