

Patient Name	Mrs. JUMMUNA DEVI	Client Name	Chirag Diagnostics	Specimen Received	29/08/17
Age/Sex	51/F	Client Code	MolQ1214CM	Specimen Type	Tissue
Patient ID	011708290095	Ref. Doctor		Collection Date	29/08/17
Specimen ID	MOLQ/B-660/17			Report Date	01/09/17

SURGICAL PATHOLOGY REPORT

Cholecystitis , Gall Bladder

DIAGNOSIS

CHOLECYSTITIS.

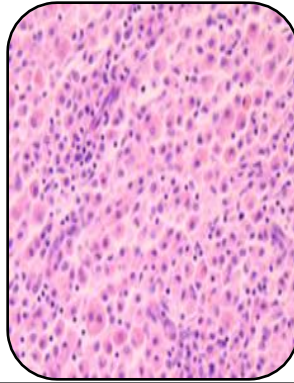

SPECIMEN

Gall Bladder

GROSS

1) Received 6x4.8cm long gall bladder with no stones.

Microscopy

1) Section examined shows ulcerative mucosa and rokitansky aschoff sinus with lymphocytes within fibrocollagenous tissue.

Note : All biopsy specimen will be stored for 15 (fifteen)days, block and slides for 5(five) years only from the time of receipt at the laboratory. No request ,for any of the above ,will be entertained after the due date.

Reference

- i) Rosai and Ackerman's Surgical Pathology.
- ii) Modern Surgical Pathology.

Gulshan Yadav, MD
Consultant Pathologist