

Patient Name	MR JAI NARAYAN	Client Name	Star Hospital	Specimen Received	28/08/17
Age/Sex	73/M	Client Code	MOLQ1255CM	Specimen Type	Tissue
Patient ID	011708280142	Ref. Doctor	AJAY GUPTA	Collection Date	28/08/17
Specimen ID	MOLQ/B-658/17			Report Date	01/08/17

SURGICAL PATHOLOGY REPORT

Benign prostatic Hyperplasia , T.U.R.P

DIAGNOSIS

BENIGN PROSTATIC HYPERPLASIA.

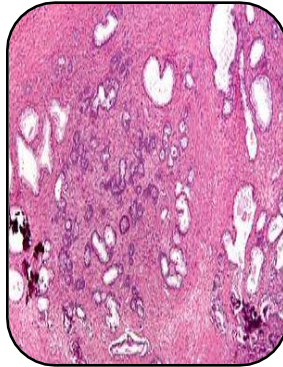

SPECIMEN

T.U.R.P

GROSS

- Received multiple greyish white tissue piece.

Microscopy

- Section examined shows bilayered prostatic glands with columnar lining epithelium and projection in the lumen with small round to oval nucleus surrounded by large number of fibrocollagenous tissue and mononuclear inflammatory cells.

Note : All biopsy specimen will be stored for 15 (fifteen)days, block and slides for 5(five) years only from the time of receipt at the laboratory. No request ,for any of the above ,will be entertained after the due date.

Reference

- Rosai and Ackerman's Surgical Pathology.
- Modern Surgical Pathology.

Gulshan Yadav, MD
Consultant Pathologist

Report generated at MolQ Laboratory, Gurgaon