

Patient Name MRS. BABY
Age/Sex 28/F
Patient ID 011708270143
Specimen ID MOLQ/B-657/17

Client Name Swastika Diagnostic
Client Code MolQ1479P
Ref. Doctor

Specimen Received 27/08/17
Specimen Type Tissue
Collection Date 27/08/17
Report Date 29/08/17

SURGICAL PATHOLOGY REPORT

Vesicular mole

DIAGNOSIS

VESICULAR MOLE

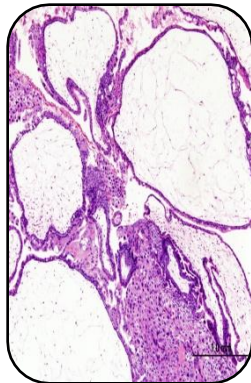

SPECIMEN

Vesicular mole

GROSS

1) Received multiple greyish white tissue pieces.

Microscopy

1) Section examined shows hydropic trophoblastic cells with blood clot.

Note : All biopsy specimen will be stored for 15 (fifteen) days, block and slides for 5 (five) years only from the time of receipt at the laboratory. No request, for any of the above, will be entertained after the due date.

Reference

- i) Rosai and Ackerman's Surgical Pathology.
- ii) Modern Surgical Pathology.



Gulshan Yadav, MD
Consultant Pathologist

Report generated at MolQ Laboratory, Gurgaon