

Patient Name	MRS ROAJMERIEY	Client Name	Apex Citi Hospital	Specimen Received	27/08/17
Age/Sex	27/F	Client Code		Specimen Type	Tissue
Patient ID	011708270096	Ref. Doctor	DR M K SAXENA	Collection Date	27/08/17
Specimen ID	MOLQ/B-656/17			Report Date	29/08/17

SURGICAL PATHOLOGY REPORT

Cholecystitis with Cholelithiasis , Gall Bladder

DIAGNOSIS

CHOLECYSTITIS WITH CHOLELITHIASIS.

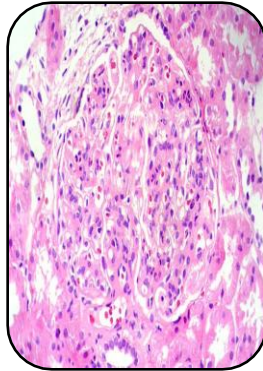

SPECIMEN

Gall Bladder

GROSS

- Received 10x3.2cm long gall bladder.
- Cut section shows stone.

Microscopy

- Section examined shows ulcerative mucosa and rokitansky aschoff sinus with lymphocyte within fibrocollagenous tissue.

Note : All biopsy specimen will be stored for 15 (fifteen)days, block and slides for 5(five) years only from the time of receipt at the laboratory. No request ,for any of the above ,will be entertained after the due date.

Reference

- Rosai and Ackerman's Surgical Pathology.
- Modern Surgical Pathology.

Gulshan Yadav, MD
Consultant Pathologist