

Patient Name	MASTER. ARJUN	Client Name	Agarwal Pathology, Agra	Specimen Received	18/08/17
Age/Sex	48 DAYS /M	Client Code	MOLQ1420CM	Specimen Type	Tissue
Patient ID	011708180257	Ref. Doctor		Collection Date	18/08/17
Specimen ID	MOLQ/B-639/17			Report Date	24/08/17

SURGICAL PATHOLOGY REPORT

Hirschprung disease , Colonic Biopsy

DIAGNOSIS

HIRSCHPRUNG DISEASE.

ADVICE: IHC ACETYLCHOLINESTERASE.

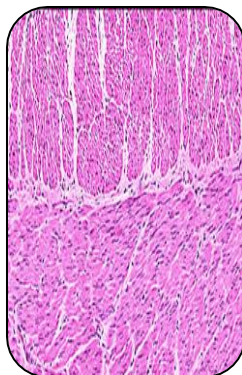

SPECIMEN

Colonic Biopsy

GROSS

1) Received 1x1cm greyish white tissue piece.

Microscopy

- Section examined shows mucosal lining epithelium having round nucleus with submucosal glands and muscle bundles with mononuclear inflammatory cells in the submucosa and nerve bundles.
- No ganglion cell seen.

Note : All biopsy specimen will be stored for 15 (fifteen)days, block and slides for 5(five) years only from the time of receipt at the laboratory. No request ,for any of the above ,will be entertained after the due date.

Reference

- Rosai and Ackerman's Surgical Pathology.
- Modern Surgical Pathology.

Gulshan Yadav, MD
Consultant Pathologist

Report generated at MolQ Laboratory, Gurgaon