

Patient Name MR. RAM NARESH	Client Name S.R. Diagnostics	Specimen Received 02/08/17
Age/Sex 60/M		Specimen Type Tissue
Patient ID 011708020090	Client Code MolQ1528CM	Collection Date 02/08/17
Specimen ID MOLQ/B-577/17	Ref. Doctor R.M.H.	Report Date 24/08/17

SURGICAL PATHOLOGY REPORT

Hamangiopericytoma , Retroperitoneal Tumour(Preliminary Report).

DIAGNOSIS

HAMANGIOPERICYTOMA.

ADVICE: IHC,CD31,CD34,VIMENTIN,ACTIN.

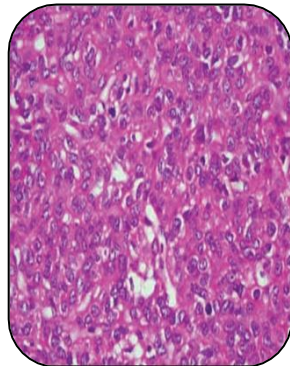

SPECIMEN

Retroperitoneal Tumour(Preliminary Report).

GROSS

- 1) Received 10x9.8cm long greyish white tissue pieces.
- 2) Well encapsulated and lobulated soft tissue.

Microscopy

- 1) Section examined shows tissue arranged in bundles with oval nucleus with mild Anisonucleosis.
- 2) Section also shows large thin walled blood vessels.

Note : All biopsy specimen will be stored for 15 (fifteen)days, block and slides for 5(five) years only from the time of receipt at the laboratory. No request ,for any of the above ,will be entertained after the due date.

Reference

- i) Rosai and Ackerman's Surgical Pathology.
- ii) Modern Surgical Pathology.

Gulshan Yadav, MD
Consultant Pathologist

Report generated at MolQ Laboratory, Gurgaon