

Patient Name	MRS. BHAGATWATI	Client Name	Vedic Hospital	Specimen Received	18/08/17
Age/Sex	39/F	Client Code	MOLQ1492CM	Specimen Type	Tissue
Patient ID	011708180090	Ref. Doctor		Collection Date	18/08/17
Specimen ID	MOLQ/B-634/17			Report Date	22/08/17

SURGICAL PATHOLOGY REPORT

Leiomyoma , Uterus with Cervix.

DIAGNOSIS

LEIOMYOMA.

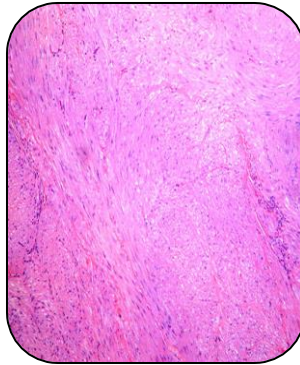

SPECIMEN

Uterus with Cervix.

GROSS

- 1) Received 9x3.8cm long uterus with cervix.
- 2) Already cut open with 1x1 cm fibroid.

Microscopy

- 1) Section examined shows small endometrial glands in proliferative phase.
- 2) Myometrium shows muscle bundles.
- 3) Cervix shows mononuclear inflammatory cells.
- 4) Fibroid shows interlacing muscle bundles.

Note : All biopsy specimen will be stored for 15 (fifteen)days, block and slides for 5(five) years only from the time of receipt at the laboratory. No request ,for any of the above ,will be entertained after the due date.

Reference

- i) Rosai and Ackerman's Surgical Pathology.
- ii) Modern Surgical Pathology.

Gulshan Yadav, MD
Consultant Pathologist