

Patient Name MRS. SHURTI JHA	Client Name Apex Citi Hospital	Specimen Received 18/08/17
Age/Sex 30/F		Specimen Type Tissue
Patient ID 011708180083	Client Code MolQ1580P	Collection Date 18/08/17
Specimen ID MOLQ/B-633/17	Ref. Doctor	Report Date 22/08/17

SURGICAL PATHOLOGY REPORT

Right Fallopian Tube confirmed and unremarkable , Right Fallopian Tube

DIAGNOSIS

RIGHT FALLOPIAN TUBE CONFIRMED AND UNREMARKABLE.

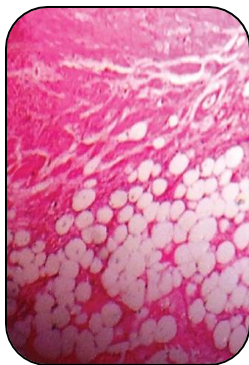

SPECIMEN

Right Fallopian tube.

GROSS

1) Received 1x1cm greyish white tissue piece.

Microscopy

1) Section examined shows tubal lining epithelium with fibrocollagenous tissue.

Note : All biopsy specimen will be stored for 15 (fifteen)days, block and slides for 5(five) years only from the time of receipt at the laboratory. No request ,for any of the above ,will be entertained after the due date.

Reference

- i) Rosai and Ackerman's Surgical Pathology.
- ii) Modern Surgical Pathology.

Gulshan Yadav, MD
Consultant Pathologist

Report generated at MolQ Laboratory, Gurgaon