

<b>Patient Name</b>	MRS. SUMITRA	<b>Client Name</b>	Chirag Diagnostics	<b>Specimen Received</b>	17/08/17
<b>Age/Sex</b>	40/F	<b>Client Code</b>	MolQ1214CM	<b>Specimen Type</b>	Tissue
<b>Patient ID</b>	011708170091	<b>Ref. Doctor</b>		<b>Collection Date</b>	17/08/17
<b>Specimen ID</b>	MOLQ/B-631/17			<b>Report Date</b>	22/08/17

## SURGICAL PATHOLOGY REPORT

### Non specific Inflammation , Stomach Biopsy

#### DIAGNOSIS

**NON SPECIFIC INFLAMMATION.**

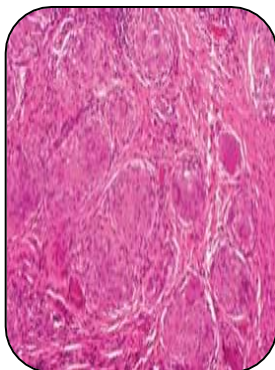

#### SPECIMEN

Stomach Biopsy

#### GROSS

- 1) Received multiple greyish white tissue piece.

#### Microscopy

- 1) Section examined shows submucosal glands having round to oval nucleus.
- 2) Deeper tissue shows mononuclear inflammatory cells.
- 3) No granuloma and no malignant cells seen.

**Note :** All biopsy specimen will be stored for 15 (fifteen)days, block and slides for 5(five) years only from the time of receipt at the laboratory. No request ,for any of the above ,will be entertained after the due date.

#### Reference

- i) Rosai and Ackerman's Surgical Pathology.
- ii) Modern Surgical Pathology.

A handwritten signature in black ink, appearing to read 'Gulshan', written over a white rectangular background.

**Gulshan Yadav, MD**  
**Consultant Pathologist**