

Patient Name	MR. DHARAMVIR SINGH	Client Name	Medicos Clinic-P	Specimen Received	16/08/17
Age/Sex	22/M	Client Code	MolQ1577P	Specimen Type	Tissue
Patient ID	011708160177			Collection Date	16/08/17
Specimen ID	MOLQ/B-628/17	Ref. Doctor		Report Date	22/08/17

SURGICAL PATHOLOGY REPORT

Non specific inflammation, Excision Biopsy

DIAGNOSIS

NON SPECIFIC INFLAMMATION.

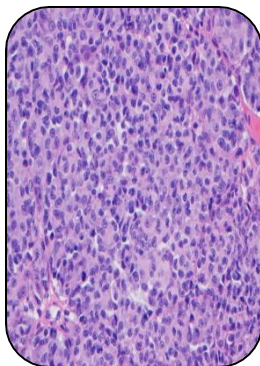

SPECIMEN

Excision Biopsy

GROSS

1) Received 1x1cm greyish white tissue piece.

Microscopy

- 1) Section examined shows Squamous lining epithelium with parakerotosis.
- 2) Deeper tissue shows fibrocollagenous tissue, blood vessels and mononuclear inflammatory cells.
- 3) No granuloma and no malignant cells seen.

Note : All biopsy specimen will be stored for 15 (fifteen)days, block and slides for 5(five) years only from the time of receipt at the laboratory. No request ,for any of the above ,will be entertained after the due date.

Reference

- i) Rosai and Ackerman's Surgical Pathology.
- ii) Modern Surgical Pathology.

Gulshan Yadav, MD
Consultant Pathologist

Report generated at MolQ Laboratory, Gurgaon