

Patient Name MR. LVELY
Age/Sex 19/M
Patient ID 011708160051
Specimen ID MOLQ/B-627/17

Client Name Gobind Hospital
Client Code MOLQ1232P
Ref. Doctor

Specimen Received 16/08/17
Specimen Type Tissue
Collection Date 16/08/17
Report Date 22/08/17

SURGICAL PATHOLOGY REPORT

sebaceous cyst , Swelling Neck

DIAGNOSIS

SEBACEOUS CYST.

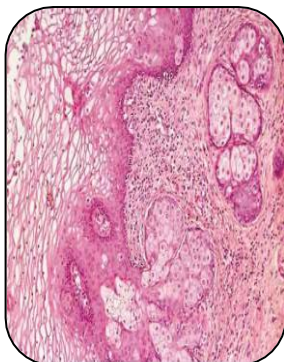

SPECIMEN

Swelling Neck

GROSS

1) Received multiple greyish white tissue piece.

Microscopy

- 1) Section examined shows Squamous lining epithelium with keratin flakes.
- 2) No granuloma and no malignant cells seen.

Note : All biopsy specimen will be stored for 15 (fifteen)days, block and slides for 5(five) years only from the time of receipt at the laboratory. No request ,for any of the above ,will be entertained after the due date.

Reference

- i) Rosai and Ackerman's Surgical Pathology.
- ii) Modern Surgical Pathology.



Gulshan Yadav, MD
Consultant Pathologist

Report generated at MolQ Laboratory, Gurgaon