

Patient Name	Mr. GANESH PRASAD	Client Name	Star Hospital	Specimen Received	15/08/17
Age/Sex	52/m	Client Code	MOLQ1255CM	Specimen Type	Tissue
Patient ID	011708150142	Ref. Doctor		Collection Date	15/08/17
Specimen ID	MOLQ/B-626/17			Report Date	21/08/17

SURGICAL PATHOLOGY REPORT

Non specific inflammation , Fistula

DIAGNOSIS

NON SPECIFIC INFLAMMATION.

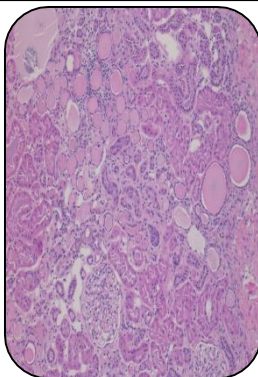

SPECIMEN

Fistula

GROSS

1) Received multiple greyish white tissue piece.

Microscopy

1) Section examined shows fibrocollagenous tissue squamous lining epithelium and inflammatory infiltrate (polymorphs and lymphocytes).

Note : All biopsy specimen will be stored for 15 (fifteen) days, block and slides for 5 (five) years only from the time of receipt at the laboratory. No request, for any of the above, will be entertained after the due date.

Reference

- i) Rosai and Ackerman's Surgical Pathology.
- ii) Modern Surgical Pathology.

Gulshan Yadav, MD
Consultant Pathologist

Report generated at MolQ Laboratory, Gurgaon