

<b>Patient Name</b>	MRS. ANJALI SHARMA	<b>Client Name</b>	Lifeaid Wellness Centre	<b>Specimen Received</b>	13/08/17
<b>Age/Sex</b>	39/F	<b>Client Code</b>	MOLQ1476CM	<b>Specimen Type</b>	Tissue
<b>Patient ID</b>	011708130145	<b>Ref. Doctor</b>		<b>Collection Date</b>	13/08/17
<b>Specimen ID</b>	MOLQ/B-618/17			<b>Report Date</b>	21/08/17

## SURGICAL PATHOLOGY REPORT

### Chronic non specific inflammation , Duodenal Biopsy

#### DIAGNOSIS

**CHRONIC NON SPECIFIC INFLAMMATION.**



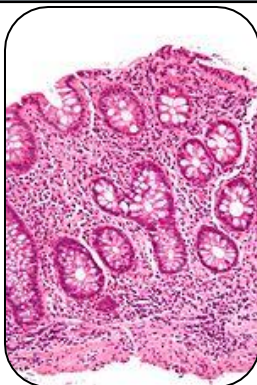

#### SPECIMEN

Duodenal Biopsy

#### GROSS

1) Received 3 tiny tissue pieces greyish white.

#### Microscopy

- 1) Section examined shows a bit of mucosal lining epithelium and villi with oval nucleus.
- 2) Submucosa shows glands and mononuclear inflammatory cells(plasma cells and lymphocytes).
- 3) No granuloma and no malignant cells seen.

**Note :** All biopsy specimen will be stored for 15 (fifteen)days, block and slides for 5(five) years only from the time of receipt at the laboratory. No request ,for any of the above ,will be entertained after the due date.

#### Reference

- i) Rosai and Ackerman's Surgical Pathology.
- ii) Modern Surgical Pathology.

**Gulshan Yadav, MD**  
Consultant Pathologist