

Patient Name	MRS. SHALLEY SHARMA	Client Name	Lifeaid Wellness Centre	Specimen Received	13/08/17
Age/Sex	28/F			Specimen Type	Tissue
Patient ID	011708130143	Client Code	MOLQ1476CM	Collection Date	13/08/17
Specimen ID	MOLQ/B-617/17	Ref. Doctor		Report Date	21/08/17

SURGICAL PATHOLOGY REPORT

Dermoid Cyst

DIAGNOSIS

DERMOID CYST

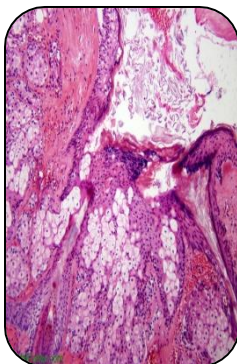

SPECIMEN

Dermoid Cyst

GROSS

- 1) Received 4x2.8cm tissue piece.
- 2) Already cut open with cheesy material with hair.

Microscopy

- 1) Section examined shows fibrocollagenous tissue having bundles squamous epithelial cells and blood vessels.

Note : All biopsy specimen will be stored for 15 (fifteen)days, block and slides for 5(five) years only from the time of receipt at the laboratory. No request ,for any of the above ,will be entertained after the due date.

Reference

- i) Rosai and Ackerman's Surgical Pathology.
- ii) Modern Surgical Pathology.

Gulshan Yadav, MD
Consultant Pathologist