

**Patient Name** MRS. RACHNA  
**Age/Sex** 31/F  
**Patient ID** 011708130030  
**Specimen ID** MOLQ/B-613/17

**Client Name** Satyam Hospital,  
MadanPuri  
**Client Code** MOLQ1413CM  
**Ref. Doctor**

**Specimen Received** 13/07/17  
**Specimen Type** Tissue  
**Collection Date** 13/07/17  
**Report Date** 21/07/17

## SURGICAL PATHOLOGY REPORT

### Leiomyoma , Vaginal Mass

#### DIAGNOSIS

**LEIOMYOMA.**

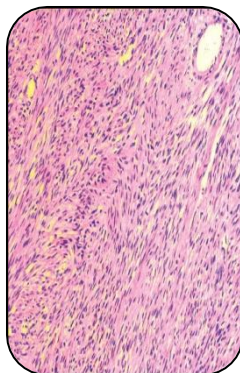

#### SPECIMEN

Vaginal Mass

#### GROSS

- 1) Received 2x3cm globular tissue piece and capsulated.

#### Microscopy

- 1) Section examined shows interlacing muscle bundles, blood vessels.
- 2) No malignant cells seen.

**Note :** All biopsy specimen will be stored for 15 (fifteen)days, block and slides for 5(five) years only from the time of receipt at the laboratory. No request ,for any of the above ,will be entertained after the due date.

#### Reference

- i) Rosai and Ackerman's Surgical Pathology.
- ii) Modern Surgical Pathology.



**Gulshan Yadav, MD**  
**Consultant Pathologist**

*Report generated at MolQ Laboratory, Gurgaon*