

Patient Name	MRS. RUDHA	Client Name	North Delhi Diagnostic	Specimen Received	13/08/17
Age/Sex	30/F	Client Code	MOLQ1219P	Specimen Type	Tissue
Patient ID	011708130016	Ref. Doctor	SKY LINE HOSPITAL	Collection Date	13/08/17
Specimen ID	MOLQ/B-612/17			Report Date	21/08/17

SURGICAL PATHOLOGY REPORT

Infective Cystic Lesion , Right Wrist

DIAGNOSIS

INFECTIVE CYSTIC LESION.

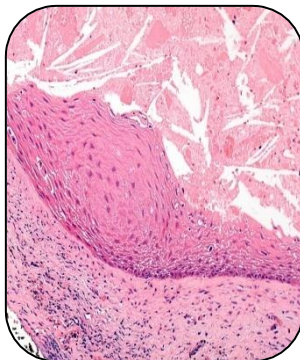

SPECIMEN:

Right Wrist

GROSS:

- 1) Received 2x2cm greyish white tissue piece.

Microscopy

- 1) Section examined shows Squamous epithelial lining with fibrocollagenous tissue, blood vessels and mononuclear inflammatory cells(lymphocytes, polymorphs, plasma cells).
- 2) No granuloma and no malignant cells seen.

Note : All biopsy specimen will be stored for 15 (fifteen)days, block and slides for 5(five) years only from the time of receipt at the laboratory. No request ,for any of the above ,will be entertained after the due date.

Reference

- i) Rosai and Ackerman's Surgical Pathology.
- ii) Modern Surgical Pathology.

Gulshan Yadav, MD
Consultant Pathologist