

<b>Patient Name</b>	MR. RAM KISAN	<b>Client Name</b>	Lifeaid Wellness Centre	<b>Specimen Received</b>	10/08/17
<b>Age/Sex</b>	73/M	<b>Client Code</b>	MOLQ1123CM	<b>Specimen Type</b>	Tissue
<b>Patient ID</b>	011708100284	<b>Ref. Doctor</b>		<b>Collection Date</b>	10/08/17
<b>Specimen ID</b>	MOLQ/B-599/17			<b>Report Date</b>	17/08/17

## SURGICAL PATHOLOGY REPORT

### Infected cystic lesion , sebaceous cyst

#### DIAGNOSIS

**INFECTED CYSTIC LESION.**

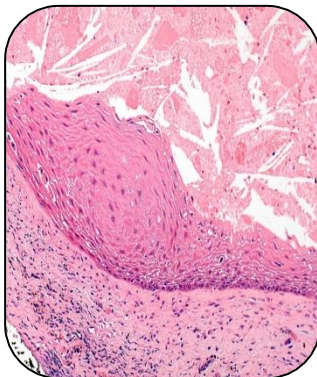

#### SPECIMEN

sebaceous cyst

#### GROSS

1) Received 2x3cm greyish white tissue piece.

#### Microscopy

- 1) Section examined shows fibrocollagenous tissue, blood vessels and inflammatory infiltrate.
- 2) No granuloma and no malignant cells seen.

**Note :** All biopsy specimen will be stored for 15 (fifteen)days, block and slides for 5(five) years only from the time of receipt at the laboratory. No request ,for any of the above ,will be entertained after the due date.

#### Reference

- i) Rosai and Ackerman's Surgical Pathology.
- ii) Modern Surgical Pathology.

**Gulshan Yadav, MD**  
Consultant Pathologist