

Patient Name	MR DINESH TRIVEDI	Client Name	Apex Citi Hospital	Specimen Received	10/08/17
Age/Sex	68/M	Client Code		Specimen Type	Tissue
Patient ID	011708100079	Ref. Doctor	DR M K SAXENA	Collection Date	10/08/17
Specimen ID	MOLQ/B-596/17			Report Date	17/08/17

SURGICAL PATHOLOGY REPORT

Benign prostatic Hyperplasia , T.U.R.P

DIAGNOSIS

BENIGN PROSTATIC HYPERPLASIA.

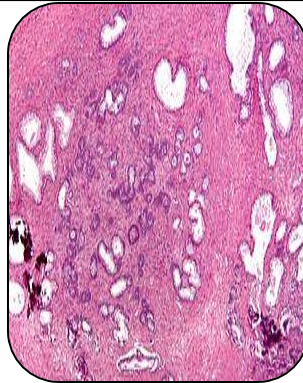

SPECIMEN

T.U.R.P

GROSS

- Received multiple greyish white tissue pieces.

Microscopy

- Section examined shows bilayered prostatic glands with columnar lining epithelium and projection in the lumen with small round to oval nucleus surrounded by large number of fibrocollagenous tissue and mononuclear inflammatory cells.

Note : All biopsy specimen will be stored for 15 (fifteen)days, block and slides for 5(five) years only from the time of receipt at the laboratory. No request ,for any of the above ,will be entertained after the due date.

Reference

- Rosai and Ackerman's Surgical Pathology.
- Modern Surgical Pathology.

Gulshan Yadav, MD
Consultant Pathologist