

| | | | | | |
|---------------------|----------------|--------------------|---------------|--------------------------|----------|
| Patient Name | MRS. RAMA DEVI | Client Name | Star Hospital | Specimen Received | 09/08/17 |
| Age/Sex | 80/F | Client Code | MOLQ1255CM | Specimen Type | Tissue |
| Patient ID | 011708090191 | Ref. Doctor | | Collection Date | 09/08/17 |
| Specimen ID | MOLQ/B-593/17 | | | Report Date | 14/08/17 |

SURGICAL PATHOLOGY REPORT

Non specific inflammation , Mucosa Urethra

DIAGNOSIS

NON SPECIFIC INFLAMMATION.

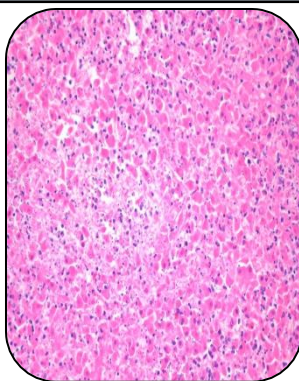

SPECIMEN

Mucosa Urethra

GROSS

- 1) Received multiple greyish white tissue piece.

Microscopy

- 1) Section examined shows fibrocollagenous tissue large number of RBC.
- 2) No granuloma and no malignant cells seen.
- 3) Section also shows lining epithelium with inflammatory cells.

Note : All biopsy specimen will be stored for 15 (fifteen)days, block and slides for 5(five) years only from the time of receipt at the laboratory. No request ,for any of the above ,will be entertained after the due date.

Reference

- i) Rosai and Ackerman's Surgical Pathology.
- ii) Modern Surgical Pathology.

Gulshan Yadav, MD
Consultant Pathologist

Report generated at MolQ Laboratory, Gurgaon