

Patient Name MRS. MANJULA
Age/Sex 82/F
Patient ID 011708080082
Specimen ID MOLQ/B-591/17

Client Name S.R. Diagnostics
Client Code MolQ1528CM
Ref. Doctor

Specimen Received 08/08/17
Specimen Type Tissue
Collection Date 08/08/17
Report Date 10/08/17

SURGICAL PATHOLOGY REPORT

Hyperkerototic Lesion , Skin Tag

DIAGNOSIS

HYPERKEROTOTIC LESION.

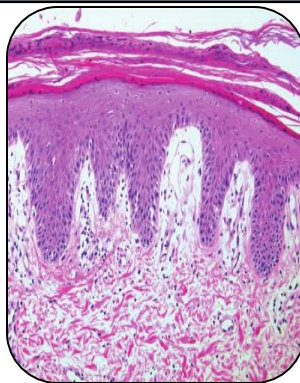

SPECIMEN

Skin Tag

GROSS

1) Received 1x1cm greyish white tissue piece.

Microscopy

- 1) Section examined shows Squamous lining epithelium with hyperkeratosis and perakerotosis.
- 2) Deeper tissue shows fibrocollagenous tissue and inflammatory cells.

Note : All biopsy specimen will be stored for 15 (fifteen)days, block and slides for 5(five) years only from the time of receipt at the laboratory. No request ,for any of the above ,will be entertained after the due date.

Reference

- i) Rosai and Ackerman's Surgical Pathology.
- ii) Modern Surgical Pathology.

Gulshan Yadav, MD
Consultant Pathologist

Report generated at MolQ Laboratory, Gurgaon