

Patient Name	MASTER. NIKHIL	Client Name	Vedic Hospital	Specimen Received	08/08/17
Age/Sex	14/M	Client Code	MOLQ1492CM	Specimen Type	Tissue
Patient ID	011708080011	Ref. Doctor		Collection Date	08/08/17
Specimen ID	MOLQ/B-589/17			Report Date	10/08/17

SURGICAL PATHOLOGY REPORT

Acute Appendicitis, Appendix

DIAGNOSIS

ACUTE APPENDICITIS.

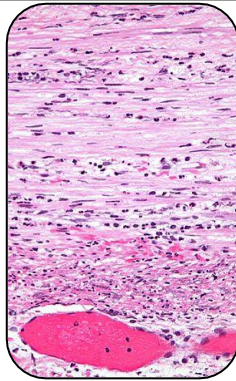

SPECIMEN

Appendix

GROSS

- Received 7.1 cm long appendix. Cut section shows fecolith.

Microscopy

- Section examined shows lymphoid follicles with ulcerative mucosa.
- Deeper tissue shows inflammatory infiltrate.

Note : All biopsy specimen will be stored for 15 (fifteen) days, block and slides for 5 (five) years only from the time of receipt at the laboratory. No request, for any of the above, will be entertained after the due date.

Reference

- Rosai and Ackerman's Surgical Pathology.
- Modern Surgical Pathology.

Gulshan Yadav, MD
Consultant Pathologist