

Patient Name	Mr. VINOD MANDAL	Client Name	Satyam Medicare Hospital	Specimen Received	23/07/17
Age/Sex	36/M	Client Code		Specimen Type	Tissue
Patient ID	011707230040	Ref. Doctor		Collection Date	23/07/17
Specimen ID	MOLQ/B-549/17			Report Date	10/08/17

SURGICAL PATHOLOGY REPORT

Hyperkerototic Lesion, Right Foot

DIAGNOSIS

HYPERKEROTOTIC LESION.

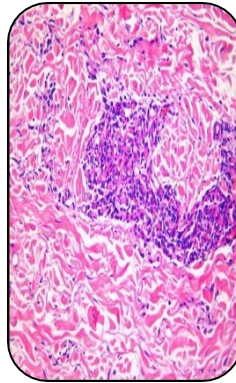

SPECIMEN

Right Foot

GROSS

1) Received 2x3cm greyish white tissue piece.

Microscopy

- 1) Section examined shows Squamous lining epithelium having small round nucleus with marked hyperkeratosis and perakerotosis.
- 2) Deeper tissue shows fibrocollagenous tissue and blood vessels.

Note : All biopsy specimen will be stored for 15 (fifteen)days, block and slides for 5(five) years only from the time of receipt at the laboratory. No request ,for any of the above ,will be entertained after the due date.

Reference

- i) Rosai and Ackerman's Surgical Pathology.
- ii) Modern Surgical Pathology.

Gulshan Yadav, MD
Consultant Pathologist

Report generated at MolQ Laboratory, Gurgaon