

| | | |
|----------------------------------|---|-----------------------------------|
| Patient Name MR. GULSHAN | Client Name Star Hospital | Specimen Received 26/07/17 |
| Age/Sex 36/M | | Specimen Type Tissue |
| Patient ID 011707260154 | Client Code MOLQ1255CM | Collection Date 26/07/17 |
| Specimen ID MOLQ/B-561/17 | Ref. Doctor DR. AJAY KUMAR GUPTA | Report Date 09/08/17 |

SURGICAL PATHOLOGY REPORT

Non specific inflammation, pilonidal sinus

DIAGNOSIS

NON SPECIFIC INFLAMMATION.

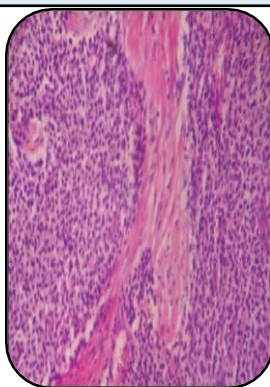

SPECIMEN

pilonidal sinus

GROSS

1) Received 3x2cm greyish white tissue piece with skin.

Microscopy

1) Section examined shows Squamous lining epithelium fibrocollagenous tissue, blood vessels and inflammatory cells.

Note : All biopsy specimen will be stored for 15 (fifteen)days, block and slides for 5(five) years only from the time of receipt at the laboratory. No request ,for any of the above ,will be entertained after the due date.

Reference

- i) Rosai and Ackerman's Surgical Pathology.
- ii) Modern Surgical Pathology.

Gulshan Yadav, MD
Consultant Pathologist

Report generated at MolQ Laboratory, Gurgaon