

Patient Name MR. ADITYA
Age/Sex 28/M
Patient ID 011708040129
Specimen ID MOLQ/B-582/17

Client Name Star Hospital
Client Code MOLQ1255CM
Ref. Doctor

Specimen Received 04/08/17
Specimen Type Tissue
Collection Date 04/08/17
Report Date 08/08/17

SURGICAL PATHOLOGY REPORT

Non specific inflammation , Pilonidal sinus.

DIAGNOSIS

NON SPECIFIC INFLAMMATION.

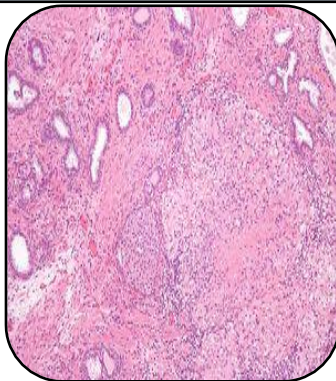

SPECIMEN

Pilonidal sinus.

GROSS

1) Received 3x2cm greyish white tissue piece.

Microscopy

1) Section examined shows fibrocollagenous tissue, squamous epithelial cells and mononuclear inflammatory cells.

Note : All biopsy specimen will be stored for 15 (fifteen)days, block and slides for 5(five) years only from the time of receipt at the laboratory. No request ,for any of the above ,will be entertained after the due date.

Reference

- i) Rosai and Ackerman's Surgical Pathology.
- ii) Modern Surgical Pathology.



Gulshan Yadav, MD
Consultant Pathologist

Report generated at MolQ Laboratory, Gurgaon