

<b>Patient Name</b>	MR.RAN SINGH	<b>Client Name</b>	Lifeaid Wellness Centre	<b>Specimen Received</b>	01/08/17
<b>Age/Sex</b>	86/M	<b>Client Code</b>	MOLQ1123CM	<b>Specimen Type</b>	Tissue
<b>Patient ID</b>	011708010099	<b>Ref. Doctor</b>		<b>Collection Date</b>	01/08/17
<b>Specimen ID</b>	MOLQ/B-576/17			<b>Report Date</b>	08/08/17

## SURGICAL PATHOLOGY REPORT

### Non specific inflammatory with reactive lymphadenitis, Right submandibular gland

#### DIAGNOSIS

**NON SPECIFIC INFLAMMATORY WITH REACTIVE LYMPHADENITIS.**



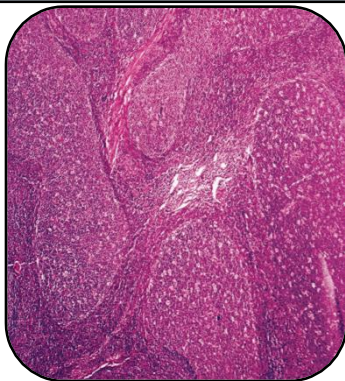

#### SPECIMEN

Right submandibular gland

#### GROSS

1) Received 5x3cm long greyish white tissue piece well and capsulated.

#### Microscopy

- 1) Section examined shows large number of glands having small round nucleus with blood vessels and ducts with inflammatory cells.
- 2) No granuloma and no malignant cells seen.
- 3) Section also shows lymphoid follicles having lymphocytes and centrocytes.

**Note :** All biopsy specimen will be stored for 15 (fifteen)days, block and slides for 5(five) years only from the time of receipt at the laboratory. No request ,for any of the above ,will be entertained after the due date.

#### Reference

- i) Rosai and Ackerman's Surgical Pathology.
- ii) Modern Surgical Pathology.

**Gulshan Yadav, MD**  
**Consultant Pathologist**