

Patient Name	MR. RAMESH CHOUDHARY	Client Name	Vardaan Diagnostic	Specimen Received	30/07/17
Age/Sex	27/M	Centre		Specimen Type	Tissue
Patient ID	011707300162	Client Code	MolQ1528CM	Collection Date	30/07/17
Specimen ID	MOLQ/B-571/17	Ref. Doctor		Report Date	08/08/17

SURGICAL PATHOLOGY REPORT

Lipoma

DIAGNOSIS

LIPOMA

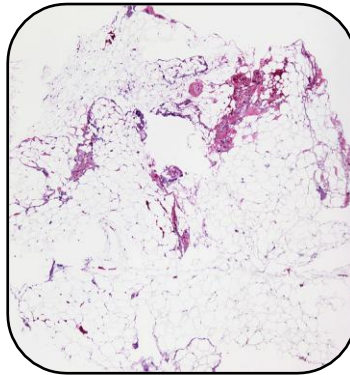

SPECIMEN:

Lipoma

GROSS :

- 1) Received 3x2cm greyish white tissue piece.

Microscopy

- 1) Section examined shows mature adipose cells and fibrocollagenous tissue.
- 2) No granuloma and no malignant cells seen.

Note : All biopsy specimen will be stored for 15 (fifteen) days, block and slides for 5 (five) years only from the time of receipt at the laboratory. No request ,for any of the above ,will be entertained after the due date.

Reference

- i) Rosai and Ackerman's Surgical Pathology.
- ii) Modern Surgical Pathology.

Gulshan Yadav, MD
Consultant Pathologist