

Patient Name MS. AMINA	Client Name Bharat Diagnostic Centre	Specimen Received 24/07/17
Age/Sex 23/F		Specimen Type Tissue
Patient ID 011707240198	Client Code	Collection Date 24/07/17
Specimen ID MOLQ/B-555/17	Ref. Doctor	Report Date 04/08/17

SURGICAL PATHOLOGY REPORT

Benign mesenchymal lesion , Upper lip swelling

DIAGNOSIS

BENIGN MESENCHYMAL LESION.

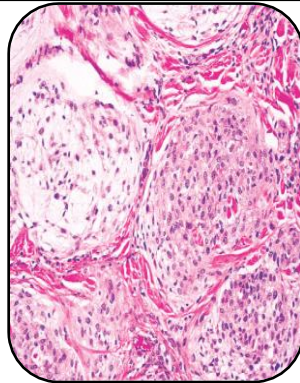

SPECIMEN

Upper lip swelling

GROSS

1) Received 1x1cm greyish white tissue piece.

Microscopy

- 1) Section examined shows glands, fibrocollagenous tissue.
- 2) Cells having oval plump nucleus.
- 3) No granuloma seen.

Note : All biopsy specimen will be stored for 15 (fifteen)days, block and slides for 5(five) years only from the time of receipt at the laboratory. No request ,for any of the above ,will be entertained after the due date.

Reference

- i) Rosai and Ackerman's Surgical Pathology.
- ii) Modern Surgical Pathology.

Gulshan Yadav, MD
Consultant Pathologist

Report generated at MolQ Laboratory, Gurgaon