

Patient Name	MRS. DAMAYANTI MOHANTY	Client Name	Vedic Hospital	Specimen Received	19/07/17
Age/Sex	43/F	Client Code	MOLQ1492CM	Specimen Type	Tissue
Patient ID	011707190145	Ref. Doctor		Collection Date	19/07/17
Specimen ID	MOLQ/B-534/17			Report Date	28/07/17

SURGICAL PATHOLOGY REPORT

Leiomyoma ,Uterus with cervix

DIAGNOSIS

LEIOMYOMA.

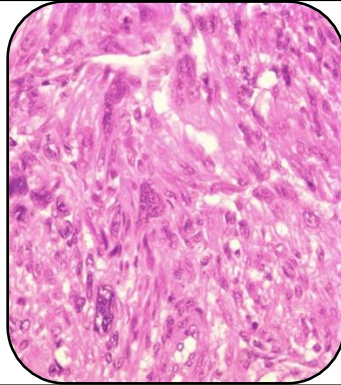

SPECIMEN

Uterus with cervix

GROSS

- 1) Received 10x8cm uterus with cervix with unilateral adnexa.
- 2) Ovary size 4x3cm .
- 3) Cut section shows 3x3cm fibroid.

Microscopy

- 1) Section examined shows endometrial proliferative phase.
- 2) Myometrium unremarkable.
- 3) Cervix shows mononuclear inflammatory cells.
- 4) Fibroid shows interlacing muscle bundles.
- 5) Ovary shows hemorrhagic cyst and tube unremarkable.

Note : All biopsy specimen will be stored for 15 (fifteen)days, block and slides for 5(five) years only from the time of receipt at the laboratory. No request ,for any of the above ,will be entertained after the due date.

Reference

- i) Rosai and Ackerman's Surgical Pathology.
- ii) Modern Surgical Pathology.

Gulshan Yadav, MD
Consultant Pathologist