

<b>Patient Name</b>	MRS. MADHU RANI	<b>Client Name</b>	Chirag Diagnostics	<b>Specimen Received</b>	17/07/17
<b>Age/Sex</b>	42/F	<b>Client Code</b>	MolQ1214CM	<b>Specimen Type</b>	Tissue
<b>Patient ID</b>	011707170007	<b>Ref. Doctor</b>		<b>Collection Date</b>	17/07/17
<b>Specimen ID</b>	MOLQ/B-527/17			<b>Report Date</b>	20/07/17

## SURGICAL PATHOLOGY REPORT

### Non specific inflammation, Colonoscopy

#### DIAGNOSIS

**NON SPECIFIC INFLAMMATION.**

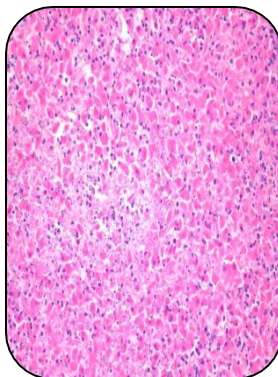

#### SPECIMEN

Colonoscopy

#### GROSS

- 1) Received tiny tissue piece greyish white .

#### Microscopy

- 1) Section examined shows mucosal lining epithelium having round to oval nucleus.
- 2) Submucosal shows glands and mononuclear inflammatory cells.
- 3) No granuloma and no malignant cells seen.

**Note :** All biopsy specimen will be stored for 15 (fifteen)days, block and slides for 5(five) years only from the time of receipt at the laboratory. No request ,for any of the above ,will be entertained after the due date.

#### Reference

- i) Rosai and Ackerman's Surgical Pathology.
- ii) Modern Surgical Pathology.

**Gulshan Yadav, MD**  
Consultant Pathologist