

<b>Patient Name</b>	MRS. SATY WATI	<b>Client Name</b>	Accurate Path (Agra)	<b>Specimen Received</b>	11/07/17
<b>Age/Sex</b>	55/F	<b>Client Code</b>		<b>Specimen Type</b>	Tissue
<b>Patient ID</b>	011707110237	<b>Ref. Doctor</b>		<b>Collection Date</b>	11/07/17
<b>Specimen ID</b>	MOLQ/B-515/17			<b>Report Date</b>	20/07/17

## SURGICAL PATHOLOGY REPORT

### Lipoma

#### DIAGNOSIS

**LIPOMA.**

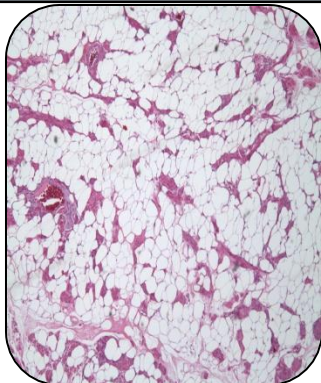

#### GROSS

#### SPECIMEN

Lipoma

- 1) Received 7x9cm long yellowish greyish white tissue piece.

#### Microscopy

- 1) Section examined shows mature adipose cells and fibrocollagenous tissue.
- 2) No granuloma and no malignant cells seen.

**Note :** All biopsy specimen will be stored for 15 (fifteen)days, block and slides for 5(five) years only from the time of receipt at the laboratory. No request ,for any of the above ,will be entertained after the due date.

#### Reference

- i) Rosai and Ackerman's Surgical Pathology.
- ii) Modern Surgical Pathology.

**Gulshan Yadav, MD**  
Consultant Pathologist