

Patient Name	MR. JAGAT SINGH	Client Name	Chiranjeev Path Lab	Specimen Received	10/07/17
Age/Sex	85/M			Specimen Type	Tissue
Patient ID	011707100165	Client Code	MOLQ1019P	Collection Date	10/07/17
Specimen ID	MOLQ/B-511/17	Ref. Doctor		Report Date	20/07/17

SURGICAL PATHOLOGY REPORT

Lipoma

DIAGNOSIS

LIPOMA.

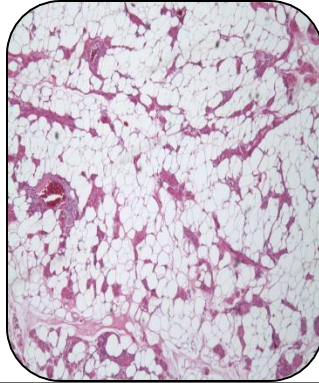

GROSS

SPECIMEN

Lipoma

- 1) Received 7x8cm long yellow greyish white tissue piece.


Microscopy

- 1) Section examined shows mature adipose cells and fibrocollagenous tissue.
- 2) No granuloma and no malignant cells seen.

Note : All biopsy specimen will be stored for 15 (fifteen) days, block and slides for 5 (five) years only from the time of receipt at the laboratory. No request, for any of the above, will be entertained after the due date.

Reference

- i) Rosai and Ackerman's Surgical Pathology.
- ii) Modern Surgical Pathology.



Gulshan Yadav, MD
Consultant Pathologist

Report generated at MolQ Laboratory, Gurgaon