

<b>Patient Name</b>	MASTER. DAKSH	<b>Client Name</b>	Navastha Diagnostics	<b>Specimen Received</b>	14/07/2017
<b>Age/Sex</b>	3.1/M	<b>Client Code</b>	MOLQ1049P	<b>Specimen Type</b>	Tissue
<b>Patient ID</b>	011707140070	<b>Ref. Doctor</b>	Dr. B. S. Popat	<b>Collection Date</b>	14/07/2017
<b>Specimen ID</b>	MOLQ/B-521/17			<b>Report Date</b>	18/07/2017

## SURGICAL PATHOLOGY REPORT

### Hyperkerrototic Lesion , Neck Swelling

#### DIAGNOSIS

**HYPERKEROTOTIC LESION.**



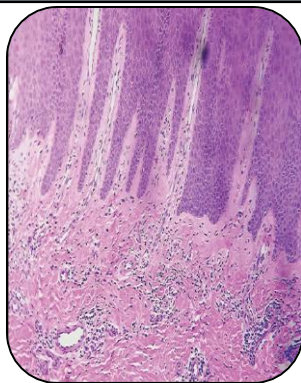

#### SPECIMEN

Neck Swelling

#### GROSS

1) Received 1x1cm greyish white tissue piece.

#### Microscopy

1) Section examined shows Squamous lining epithelium having small nucleus with hyperkeratosis and perakerotosis.

**Note :** All biopsy specimen will be stored for 15 (fifteen)days, block and slides for 5(five) years only from the time of receipt at the laboratory. No request ,for any of the above ,will be entertained after the due date.

#### Reference

- i) Rosai and Ackerman's Surgical Pathology.
- ii) Modern Surgical Pathology.

A handwritten signature in black ink, appearing to read 'Gulshan', written over a white rectangular background.

**Gulshan Yadav, MD**  
**Consultant Pathologist**