

Patient Name	MR. PREM KUMAR	Client Name	Apex Citi Hospital	Specimen Received	10/07/17
Age/Sex	49/M	Client Code	MolQ1580P	Specimen Type	Tissue
Patient ID	011707100055	Ref. Doctor	DR.M.K SAXENA	Collection Date	10/07/17
Specimen ID	MOLQ/B-508/17			Report Date	15/07/17

SURGICAL PATHOLOGY REPORT

Non specific inflammation, Gall Bladder Growth

DIAGNOSIS

NON SPECIFIC INFLAMMATION.

ADVICE : CLINICAL WITH RADIOLOGICAL CORRELATION AND WHOLE TISSUE TO BE REMOVED.

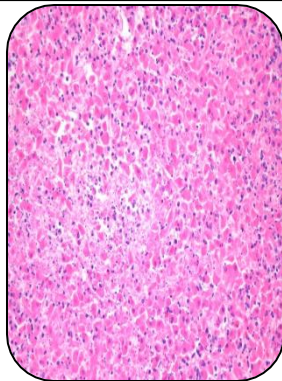

SPECIMEN

Gall Bladder Growth

GROSS

1) Received Autolyzed tissue multiple greyish white 0.5x0.5cm tissue piece.

Microscopy

- 1) Section examined shows stromal cells having oval nucleus with inflammatory infiltrate(lymphocytes).
- 2) No granuloma and no malignant cells seen.

Note : All biopsy specimen will be stored for 15 (fifteen)days, block and slides for 5(five) years only from the time of receipt at the laboratory. No request ,for any of the above ,will be entertained after the due date.

Reference

- i) Rosai and Ackerman's Surgical Pathology.
- ii) Modern Surgical Pathology.

Gulshan Yadav, MD
Consultant Pathologist

Report generated at MolQ Laboratory, Gurgaon