

Patient Name MR. BHAGCHAND	Client Name Care Diagnostics centre	Specimen Received 09/07/17
Age/Sex 48/M		Specimen Type Tissue
Patient ID 011707090208	Client Code MOLQ	Collection Date 09/07/17
Specimen ID MOLQ/B-505/17	Ref. Doctor	Report Date 13/07/17

SURGICAL PATHOLOGY REPORT

Balanoposthitis , circumcision.

DIAGNOSIS

BALANOPOSTHITIS.

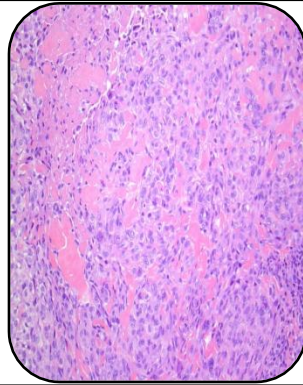

SPECIMEN

circumcision.

GROSS

- 1) Received 3x4cm greyish white tissue piece ulcerated area 3x2cm.

Microscopy

- 1) Section examined shows Squamous lining epithelium having round to oval nucleus.
- 2) Deeper tissue shows heavy inflammatory infiltrate(lymphocytes).
- 3) No granuloma seen.

Note : All biopsy specimen will be stored for 15 (fifteen)days, block and slides for 5(five) years only from the time of receipt at the laboratory. No request ,for any of the above ,will be entertained after the due date.

Reference

- i) Rosai and Ackerman's Surgical Pathology.
- ii) Modern Surgical Pathology.

Gulshan Yadav, MD
Consultant Pathologist