

Patient Name	Mrs. NIDHI BANSAL	Client Name	Satyam Hospital, MadanPuri	Specimen Received	05/07/17
Age/Sex	37/F	Client Code	MOLQ1413CM	Specimen Type	Tissue
Patient ID	011707050106	Ref. Doctor		Collection Date	05/07/17
Specimen ID	MOLQ/B-493/17			Report Date	13/07/17

SURGICAL PATHOLOGY REPORT

Right Fallopian tube confirmed and unremarkable, Right fallopian tube.

DIAGNOSIS

RIGHT FALLOPIAN TUBE CONFIRMED AND UNREMARKABLE.

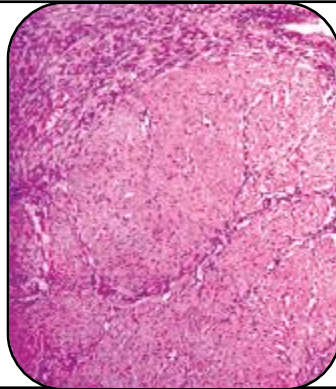

SPECIMEN

Right fallopian tube.

GROSS

i) Received 1x1cm greyish white tissue piece.

Microscopy

Section examined shows tubal lining epithelium with fibrocollagenous tissue.

Note : All biopsy specimen will be stored for 15 (fifteen)days, block and slides for 5(five) years only from the time of receipt at the laboratory. No request ,for any of the above ,will be entertained after the due date.

Reference

- i) Rosai and Ackerman's Surgical Pathology.
- ii) Modern Surgical Pathology.

Gulshan Yadav, MD
Consultant Pathologist