

Patient Name	MR. ASHOK KUMAR JAIWAL	Client Name	Lifeaid Wellness Centre	Specimen Received	04/07/17
Age/Sex	62/M	Client Code	MOLQ1123CM	Specimen Type	Tissue
Patient ID	011707040009	Ref. Doctor		Collection Date	04/07/17
Specimen ID	MOLQ/B-489/17			Report Date	07/07/17

SURGICAL PATHOLOGY REPORT

Benign Mesenchymal Lesion, Sebaceous Cyst

DIAGNOSIS

BENIGN MESENCHYMAL LESION.

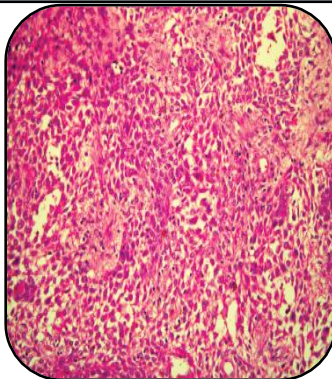

SPECIMEN

Sebaceous Cyst.

GROSS

1) Received 4x3cm greyish white tissue piece.

Microscopy

- 1) Section examined shows muscle bundles, fibrocollagenous tissue and RBC.
- 2) No granuloma and no malignant cells seen.

Note : All biopsy specimen will be stored for 15 (fifteen) days, block and slides for 5 (five) years only from the time of receipt at the laboratory. No request, for any of the above, will be entertained after the due date.

Reference

- i) Rosai and Ackerman's Surgical Pathology.
- ii) Modern Surgical Pathology.

Gulshan Yadav, MD
Consultant Pathologist