

Patient Name MR. JAI SINGH
Age/Sex 40/M
Patient ID 011707020042
Specimen ID MOLQ/B-484/17

Client Name Star Hospital
Client Code MOLQ1255CM
Ref. Doctor

Specimen Received 02/07/17
Specimen Type Tissue
Collection Date 02/07/17
Report Date 05/07/17

SURGICAL PATHOLOGY REPORT

Epidermal cyst, Left Neck cyst

DIAGNOSIS

EPIDERMAL CYST.

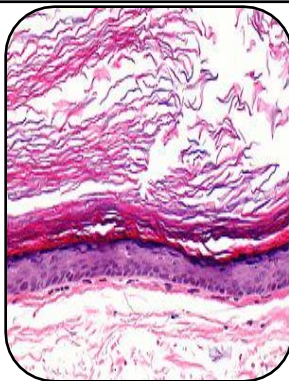

SPECIMEN

Left Neck cyst

GROSS

1) Received 1x1cm greyish white tissue piece.

Microscopy

- 1) Section examined shows Squamous lining epithelium having small round nucleus with fibrocollagenous tissue, keratin flakes, mature adipose cells.
- 2) No granuloma seen.

Note : All biopsy specimen will be stored for 15 (fifteen) days, block and slides for 5 (five) years only from the time of receipt at the laboratory. No request, for any of the above, will be entertained after the due date.

Reference

- i) Rosai and Ackerman's Surgical Pathology.
- ii) Modern Surgical Pathology.



Gulshan Yadav, MD
Consultant Pathologist

Report generated at MolQ Laboratory, Gurgaon